Source: radiopaedia

Homer Wright Rosettes

Neuropil - dense network of unmyelinated, interwoven neuronal processes & glial filaments

- Neuroblastoma
- Medulloblastoma
- PNETs (Primitive neuroectodermal tumors)
- Pineoblastoma

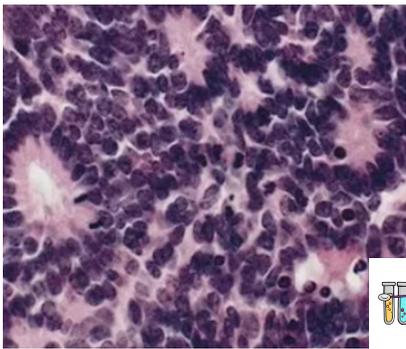

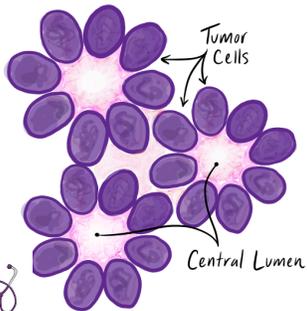

Source: AFIP atlas of tumor pathology

Flexner-Wintersteiner Rosettes (true rosette)

Central lumen formed by cell borders; no basement membrane
Has features of primitive photoreceptor cells

- Retinoblastoma
- Medulloepithelioma



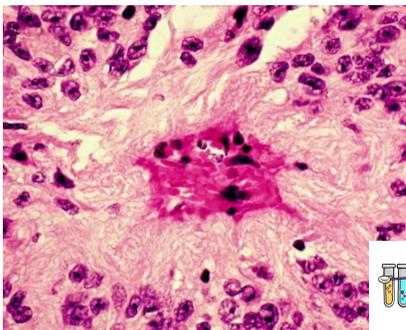

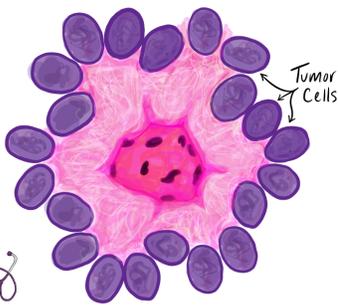

Source: smallcollation

Perivascular Pseudorosette

"pseudo" rosette because central structure isn't part of the tumor

- Ependymoma
- Central Neurocytoma
- Glioblastoma

